Renal tumors of adults

Urinary Tract Tumors

2%-3% of all cancers in adults.

 The most common malignant tumor of the kidney is renal cell carcinoma.

 Tumors of the lower urinary tract are twice as common as renal cell carcinomas.

Renal Cell Carcinoma (RCC)

- Origin: renal tubular epithelium.
- in cortex.
- 2%-3% of all cancers in adults.
- 6th-7th decades.
- M:F 2:1

Predisposing factors

- smoking
- hypertension
- obesity
- occupational exposure to cadmium (nickel-cadmium batteries, etc).
- chronic dialysis & acquired polycystic disease

New classification based on the molecular origins of these tumors

- 1-Clear Cell Carcinomas
- 2-Papillary Renal Cell Carcinomas
- 3-Chromophobe Renal Carcinomas

1-Clear Cell Carcinomas

- most common type (70%-80% of RCC).
- cells with clear or granular cytoplasm.
- may be:
- 1-Sporadic
- 2-Familial (including von Hippel-Lindau (VHL) disease)
- The VHL gene is involved in familial and also sporadic clear cell carcinomas (60%).

VHL disease

- VHL gene on chromosome 3p25 is a tumor suppressor gene involved in limiting the angiogensis in response to hypoxia
- autosomal dominant
- predisposition to a variety of neoplasms:
- 1- hemangioblastomas of cerebellum
- 2- bilateral renal cysts
- 3- bilateral & multiple renal clear cell carcinomas (40%-60%).
- 4- Pheochromocytoma

2-Papillary Renal Cell Carcinomas

- 10% to 15%.
- papillary growth pattern.
- multifocal and bilateral
- familial and sporadic forms.
- MET proto-oncogene on ch7q31.
- increased gene dosage due to duplications of chromosome 7 →↑ growth in proximal tubular epithelial cells

3-Chromophobe Renal Carcinomas

- least common (5%)
- from intercalated cells of collecting ducts.
- tumor cells stain more darkly (i.e., they are less clear) than cells in clear cell ca.
- multiple losses of entire chromosomes, including 1, 2, 6, 10, 13, 17, and 21.
- extreme hypodiploidy.
- good prognosis.

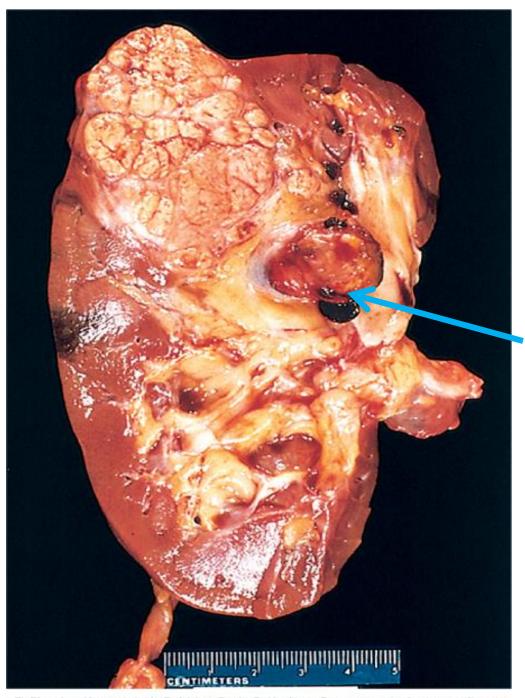

Renal cell carcinoma: yellowish, spherical neoplasm in one pole of kidney.

Note the tumor in the dilated, thrombosed renal vein.

Renal cell carcinoma (clear cell pattern)

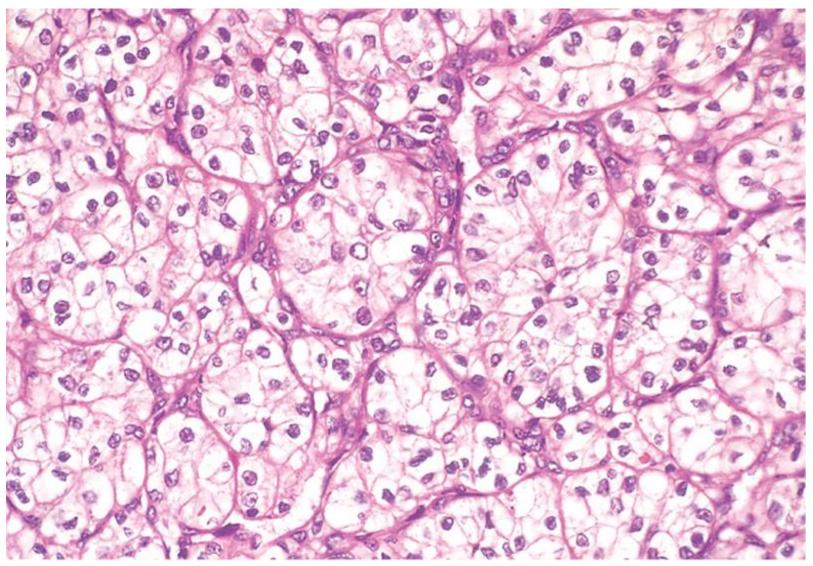

© Elsevier. Kumar et al: Robbins Basic Pathology 8e - www.studentconsult.com

Clinical Course of all RCC

The characteristic triad of:

- 1- painless hematuria (50%)
- 2- palpable abdominal mass
- 3- dull flank pain

4-Fever

5-Polycythemia (5% - 10%): elaboration of erythropoietin by tumor.

6- other Paraneoplastic syndromes:

- 1-hypercalcemia
- 2-Hypertension
- 3-Cushing syndrome
- 4-feminization or masculinization

- metastases most commonly to lungs and bones.
- may invade the renal vein, sometimes extending to inferior vena cava and even into the right side of the heart.

Urothelial tumors (transitional cell carcinoma)

- classified into :
- 1 -benign papilloma.
- 2-papillary urothelial neoplasms of low grade
- 3-papillary urothelial carcinoma of high grade

Transitional cell carcinoma of bladder

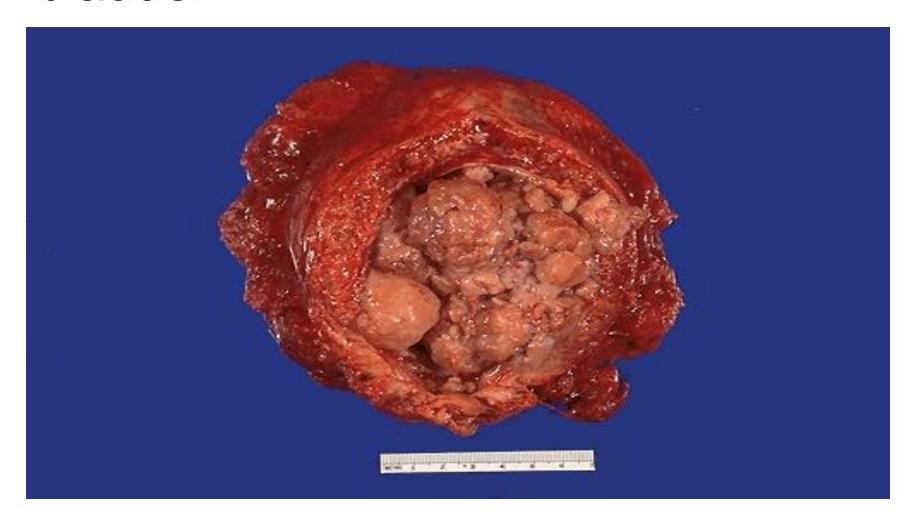

Urothelial (transitional) cell carcinomas

- Low-grade carcinomas are rarely invasive.
- may recur after removal.
- staging at the time of initial diagnosis is the most important prognostic factor

Papillary Urothelial (transitional) carcinoma-low grade

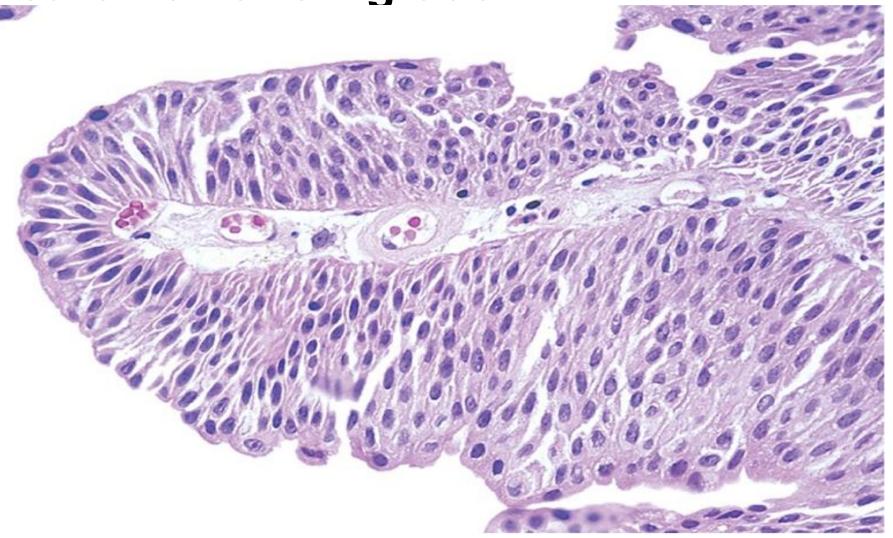

squamous cell carcinomas

- only 5% of bladder cancers
- Associated with:
- Schistosomiasis infection
- chronic inflammation
- stone formation

Clinical Course of bladder cancers

- Painless hematuria.
- M:F 3:1
- 50 to 70 years.
- Prognosis
- low-grade shallow → good prognosis.
- High grade lesions + deep → bad

- Predisposing factors of bladder cancers :
- not familial.
- **1- β-naphthylamine (**paints; cigarettes)
- 2- Cigarette smoking.
- 3- Chronic cystitis.
- 4- Schistosomiasis.
- 5- drugs as cyclophosphamide.

- Treatment:
- transurethral resection
- (BCG) injections → granulomatous reaction (immune response against cancer)
- Follow-up for recurrence with cystoscopy and urine cytologic studies for the rest of life.
- Radical cystectomy and chemotherapy for advanced cases

Papillary urothelial carcinoma of ureter & renal pelvis

- rarest tumors of the collecting system (5%).
- Painless hematuria
- pain in costovertebral angle; hydronephrosis
- 5-year survival rate is less than 10%.

Renal tumors of childhood

Wilms Tumor

- 3rd most common solid cancer < 10 years.
- derived from the mesoderm.
- sporadic or familial (autosomal dominant).
- Mutations: WT-1and 2 genes.
- primitive glomerular and tubular structures
- Treatment: surgery & chemotherapy

Wilm's tumor of the kidney



Wilm's tumor nests and sheets of dark blue cells at the left with compressed normal renal parenchyma at the right.

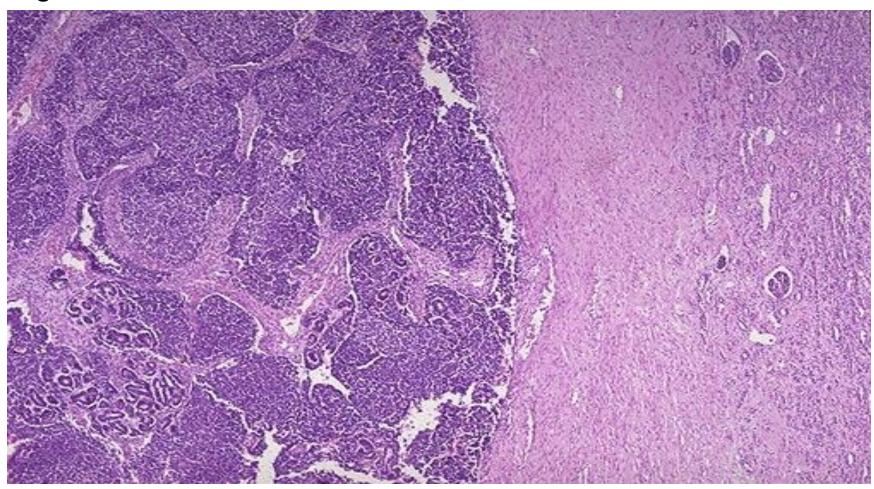

The tumor shows attempts to form primitive glomerular and tubular structures

